Persistent Cardiac MRI Findings in a Cohort of Adolescents with post COVID-19 mRNA vaccine myopericarditis

Jenna Schauer, MD, Sujatha Buddhe, MD, MS, Avanti Gulhane, MD, DNB, FSCMR, Eyal Sagiv, MD, PhD, Matthew Studer, MD, Jessica Colyer, MD, MBA, Sathish Mallenahalli Chikkabyrappa, MD, Yuk Law, MD, Michael A. Portman, MD

PII: S0022-3476(22)00282-7

DOI: https://doi.org/10.1016/j.jpeds.2022.03.032

Reference: YMPD 12906

To appear in: The Journal of Pediatrics

Received Date: 7 February 2022

Revised Date: 17 March 2022

Accepted Date: 23 March 2022

Please cite this article as: Schauer J, Buddhe S, Gulhane A, Sagiv E, Studer M, Colyer J, Chikkabyrappa SM, Law Y, Portman MA, Persistent Cardiac MRI Findings in a Cohort of Adolescents with post COVID-19 mRNA vaccine myopericarditis, *The Journal of Pediatrics* (2022), doi: https://doi.org/10.1016/j.jpeds.2022.03.032.

This is a PDF file of an article that has undergone enhancements after acceptance, such as the addition of a cover page and metadata, and formatting for readability, but it is not yet the definitive version of record. This version will undergo additional copyediting, typesetting and review before it is published in its final form, but we are providing this version to give early visibility of the article. Please note that, during the production process, errors may be discovered which could affect the content, and all legal disclaimers that apply to the journal pertain.

© 2022 Published by Elsevier Inc.



Persistent Cardiac MRI Findings in a Cohort of Adolescents with post COVID-19 mRNA vaccine myopericarditis

Jenna Schauer, MD¹

Sujatha Buddhe, MD, MS¹

Avanti Gulhane, MD, DNB, FSCMR²

Eyal Sagiv, MD, PhD¹

Matthew Studer, MD¹

Jessica Colyer, MD, MBA¹

Sathish Mallenahalli Chikkabyrappa, MD¹

Yuk Law, MD¹

Michael A. Portman, MD¹

¹Seattle Children's Hospital, Department of Pediatrics, University of Washington

²Department of Radiology, University of Washington

Corresponding Author:

Jenna Schauer

4800 Sandpoint Way NE, Seattle WA, 98105

516-359-0965 Jenna.Schauer@seattlechildrens.org

No funding was received for this research

The authors declare no conflicts of interest. Abstract

We describe the evolution of Cardiac MRI (CMR) findings in 16 patients, 12-17 years of age, with myopericarditis after the second dose of the Pfizer mRNA COVID-19 vaccine. Although all patients showed rapid clinical improvement, many had persistent CMR findings at 3-8 month follow up.

Abbreviations

Late gadolinium enhancement (LGE) Coronavirus disease of 2019 (COVID-19)

Nonsteroidal anti-inflammatory drugs (NSAIDs)

Intravenous immunoglobulin (IVIG)

Left ventricle (LV)

Left ventricular ejection fraction (LVEF)

Global Longitudinal Strain (GLS)

Myopericarditis, , has emerged as an important adverse event following COVID-19 mRNA vaccination, particularly in adolescents [1]. Patients typically exhibit chest pain and an elevated serum troponin level in the days following the COVID-19 mRNA vaccine. They usually are hemodynamically stable, and symptoms and cardiac biomarkers normalize within a few days [2]. cardiac magnetic resonance studies, when performed early, frequently demonstrate abnormalities such as edema and late gadolinium enhancement (LGE), meeting Lake Louise Criteria for diagnosing myocarditis noninvasively [2,3]. In classical myocarditis LGE can be predictive of a poor outcome [5]. Little is known about the prognostic value or expected evolution of these CMR abnormalities associated with post-COVID-19 mRNA vaccine myopericarditis. In this case series we report the evolution of CMR imaging compared with initial, acute phase, CMR in our cohort of patients with myopericarditis post COVID-19 mRNA vaccine.

Methods

This case review includes patients younger than 18 years of age presenting to Seattle Children's Hospital with chest pain and elevated serum troponin level from April 1, 2021 to January 7, 2022 within one week of receiving the second dose of the Pfizer COVID-19 mRNA vaccine. Institutional Review Board approval was obtained. All patients were evaluated by a pediatric cardiologist, underwent ECG and echocardiogram, and were admitted for observation with telemetry, serial troponin measurements, and repeat cardiac testing as needed. All patients underwent CMR within 1 week of initial presentation and had repeat CMR imaging at 3-8 months follow up. CMR was performed on a 1.5 T Siemens scanner. CMR analysis was performed using CVI42 (version 5.11.4, Circle Cardiovascular Imaging Inc., Alberta Canada). Patients were excluded if they did not undergo CMR or did not have a follow up CMR. Initial and follow up CMR data for each patient were reviewed and compared using paired Student *t*-test. Statistical significance was defined as a p < 0.05. Statistical analysis was performed using SPSS 27 (SPSS Inc., Chicago, IL).

3

Results

A total of 35 patients with the diagnosis of myopericarditis associated with Pfizer COVID-19 mRNA vaccine are followed at our institution. Twelve patients were excluded as they never had CMR due to delayed presentation after initial symptoms resolved or admission to other centers. Six patients were excluded as they did not have a follow up CMR, either because they followed up out of state or a study is still pending. One patient was excluded as initial CMR was performed 3 weeks after presentation. Sixteen patients who had both acute phase and follow-up CMR available for review comprised the final cohort. This group had a median age of 15 years (range, 12-17), were mostly male (n=15, 94%), white and non-Hispanic (n= 14, 88%). One patient was Asian and one patient was American Indian. Median time to presentation from the second dose of the Pfizer COVID-19 mRNA vaccine was 3 days (range 2-4 days). All patients had chest pain. The most common other presenting symptoms were fever (n=6, 37.5%) and shortness of breath (n=6, 37.5%). All patients had elevated serum troponin levels (median 9.15 ng/mL, range 0.65-18.5, normal < 0.05 ng/mL). Twelve patients had c- reactive protein (CRP) measured with median value 3.45 mg/dL, range 0-6.5 mg/dL, normal < 0.08 mg/dL.

Ten (62.5%) patients had an abnormal electrocardiogram (ECG), with the most common finding being diffuse ST segment elevation. All patients had an echocardiogram on admission; 14/16 patients had normal left ventricular (LV) systolic function; two patients demonstrated mildly reduced LV systolic function with no dilation. Left ventricular ejection fraction (LVEF) for these two patients was 45% and 53% (normal > 55%). Median left LVEF was 59% (range 45-69%). No patients had pericardial effusion.

The initial CMRs were performed within 1 week of presentation (median 2, range 0-7 days). All were abnormal; all showed evidence of edema by T2 imaging and 15/16 had LGE in a patchy subepicardial to transmural pattern with predilection for the inferior LV free wall. Distribution of LGE can be seen in Figure 1. LV regional wall motion abnormalities were noted in 2 patients. CMR median LVEF% was 54%, range 46-63%. CMR LVEF was mildly decreased in 7 patients. CMR global

longitudinal strain (GLS%) measurements were abnormal in 12 patients (median -16.1%, range -13.2% to -18.1%, normal <-18%).

All patients were treated with nonsteroidal anti-inflammatory drugs (NSAIDs): 75% (n=12) received scheduled dosing (mostly, 10 mg/kg ibuprofen every 8 hours) with the remaining 4 receiving NSAIDs as needed for pain. The median time from vaccination to NSAID initiation was 2.5 days (range 0-4 days) and from symptom onset to NSAID initiation was 1 day (range 0-4 days). The two patients who presented with echocardiographic LV dysfunction were treated with intravenous immunoglobulin (IVIG) plus a corticosteroid per our institutional pathway for treatment of myocarditis[2]. One additional patient received IVIG without corticosteroids. Median hospital length of stay was 2 days (range 1-4 days) with no ICU admission and no significant morbidity or mortality. All patients had resolution of chest pain and down-trending serum troponin level prior to discharge.

All patients underwent follow up CMR at 3-8 months after their initial study (median 3.7 months, range 2.8-8.1 months). The results are compared in Table I. Follow up CMR LVEF (57.7 ±2.8%) was significantly improved from initial (54.5 ± 5.5%, p < 0.05), and none of the patients had regional wall motion abnormalities. LVEF by echocardiogram was normal for all patients at the time of follow up. Eleven patients (68.8%) had persistent LGE, although there was a significant decrease in the quantifiable LGE% (8.16± 5.74%) from the initial study (13.77± 8.53%, p <0.05). Cardiac edema resolved in all but one patient. GLS% remained abnormal in most patients (75%, mean -16.4 ± 2.1%) at follow up without significant change from the initial study (-16.0 ± 1.7, p = 0.6). Examples of initial and follow up CMR images are shown in Figure 2. The patient who received IVIG alone and one patient who received IVIG plus corticosteroid had resolution of LGE, and the other had persistence of LGE.

Eight patients (5 of whom had persistent LGE) underwent 24-hour cardiac rhythm monitoring, all of which studies were normal. Six patients, all with persistent LGE, underwent exercise tests, all of which were normal. Four patients complained of intermittent chest pain at follow up with no identifiable abnormality on evaluation; no therapy or intervention was required. No patient received heart failure medication.

5

DISCUSSION

We previously reported 15 patients with clinically suspected SARS-CoV-2 mRNA vaccine induced myopericarditis. All patients had an abnormal CMR, with edema and or LGE in addition to clinical symptoms and troponin elevation, and some had abnormal ECG or echocardiogram [3]. We have since established a clinical protocol for serial CMR performance in these patients consistent with the 2021 American Heart Association (AHA) statement that stressed the risk of sudden cardiac death, particularly with exercise, while active inflammation is present. [6]. our patients were restricted from exercise on discharge. Repeat CMR was performed within 3-6 months to guide next clinical decision-making steps; timing was modified in some individuals based on scanner accessibility and safety precautions during the COVID-19 pandemic. Although symptoms were transient and most patients appeared to respond to treatment (soley with NSAIDS), we demonstrated persistence of abnormal findings on CMR at follow up in most patients, albeit with improvement in extent of LGE.

CMR has increasingly been identified as an important diagnostic tool for myocarditis given its ability to identify subclinical injury and fibrosis by markers of LGE and edema. CMR also has been utilized in longitudinal follow up of patients with myocarditis to help therapeutic management, although exact screening protocols remain controversial[6].

The presence of LGE is an indicator of cardiac injury and fibrosis and has been strongly associated with worse prognosis in patients with classical acute myocarditis. In a meta-analysis including 8 studies, Yang et al found that presence of LGE is a predictor of all cause death, cardiovascular death, cardiac transplant, rehospitalization, recurrent acute myocarditis and requirement for mechanical circulatory support[5]. Similarly, Georgiopoulos et al found presence and extent of LGE to be a significant predictor of adverse cardiac outcomes in an 11 study meta-analysis[7].

The persistence of LGE over time and its prognostic value is less well established. Malek et al found that in a cohort of 18 patients with myocarditis, nearly 70% had persistent CMR changes at a median follow-up time of 7 months[5]. Dubey et al found similar findings in their cohort of 12 pediatric

patients, with persistence of LGE in all patients despite resolution of edema[9]. Prognostic meaning of LGE in vaccine associated myopericarditis requires further study.

Strain analysis by CMR also has been shown to have prognostic utility in myocarditis even in the setting of normal LV function[10]. Strain testing can be performed without use of contrast material and can be particularly useful in situations where contrast administration is challenging or contraindicated. Notably, in our cohort, though there was significant reduction in LGE at follow up, abnormal strain persisted for the majority of patients at follow up.

This study has certain limitations. Patients who did not seek medical attention during acute illness or did not present with significant symptoms and require hospitalization were not captured, and their disease course may be different. Incomplete CMR data on other patients precludes extrapolation of our CMR findings to all who experienced mRNA vaccine-related myopericarditis. In addition, follow-up CMR timeframes varied from patient to patient making it difficult to predict the timing of CMR changes over time. the total number of patients reported is small, limiting ability to draw conclusions about the effect of treatment modalities or to generalize regarding outcomes of vaccine-associated myopericarditis.

In a cohort of adolescents with COVID-19 mRNA vaccine-related myopericarditis, a large portion have persistent LGE abnormalities, raising concerns for potential longer-term effects. Despite these persistent abnormalities, all patients had rapid clinical improvement and normalization of echocardiographic measures of systolic function. For patients with short acute illness, no dysfunction demonstrated by echocardiogram at presentation and resolution of symptoms at follow up, return to sports was guided by normalization of CMR alone. In patients with persistent CMR abnormalities we performed exercise stress testing prior to sports clearance per myocarditis recommendations[6]. We plan to repeat CMR at 1 year post-vaccine for our cohort to assess for resolution or continued CMR changes.

The CDC notes that even though the absolute risk for myopericarditis following mRNA COVID-19 vaccine is small, the relative risk is higher for particular groups, including males 12-39 years of age. Some studies have suggested that increasing the interval between the first and second dose may reduce the incidence of myopericarditis in this population [11]. These data led to an extension in CDC

7

recommended dosing interval between dose 1 and dose 2 to 8 weeks. Further follow up assessment and larger multicenter studies are needed to determine the ultimate clinical significance of persistent CMR abnormalities in patients with post COVID-19 vaccine myopericarditis

REFERENCES

- [1] Gargano JW, Wallace M, Hadler SC, Langley G, Su JR, Oster ME, et al. Morbidity and Mortality Weekly Report Use of mRNA COVID-19 Vaccine After Reports of Myocarditis Among Vaccine Recipients: Update from the Advisory Committee on Immunization Practices-United States, June 2021 2021;70. https://doi.org/10.1161/CIR.00000000000239?url_.
- Kohli U, Desai L, Chowdhury D, Harahsheh AS, Yonts AB, Ansong A, et al. mRNA Coronavirus-19 Vaccine–Associated Myopericarditis in Adolescents: A Survey Study. The Journal of Pediatrics 2021. https://doi.org/10.1016/j.jpeds.2021.12.025.
- [3] Truong DT, Dionne A, Muniz JC, McHugh KE, Portman MA, Lambert LM, et al. Clinically Suspected Myocarditis Temporally Related to COVID-19 Vaccination in Adolescents and Young Adults. Circulation 2021. https://doi.org/10.1161/circulationaha.121.056583.
- [4] Schauer J, Buddhe S, Colyer J, Sagiv E, Law Y, Mallenahalli Chikkabyrappa S, et al.
 Myopericarditis After the Pfizer Messenger Ribonucleic Acid Coronavirus Disease Vaccine in
 Adolescents. Journal of Pediatrics 2021;238:317–20. https://doi.org/10.1016/j.jpeds.2021.06.083.
- [5] Yang F, Wang J, Li W, Xu Y, Wan K, Zeng R, et al. The prognostic value of late gadolinium enhancement in myocarditis and clinically suspected myocarditis: systematic review and metaanalysis. European Radiology 2020;30:2616–26. https://doi.org/10.1007/s00330-019-06643-5.
- [6] Law YM, Lal AK, Chen S, Čiháková D, Cooper LT, Deshpande S, et al. Diagnosis and Management of Myocarditis in Children: A Scientific Statement from the American Heart Association. Circulation 2021:E123–35. https://doi.org/10.1161/CIR.000000000001001.
- [7] Georgiopoulos G, Figliozzi S, Sanguineti F, Aquaro GD, di Bella G, Stamatelopoulos K, et al.
 Prognostic Impact of Late Gadolinium Enhancement by Cardiovascular Magnetic Resonance in
 Myocarditis: A Systematic Review and Meta-Analysis. Circulation: Cardiovascular Imaging
 2021:55–65. https://doi.org/10.1161/CIRCIMAGING.120.011492.
- [8] Małek ŁA, Kamińska H, Barczuk-Falęcka M, Ferreira VM, Wójcicka J, Brzewski M, et al. Children With Acute Myocarditis Often Have Persistent Subclinical Changes as Revealed by

Cardiac Magnetic Resonance. Journal of Magnetic Resonance Imaging 2020;52:488–96. https://doi.org/10.1002/jmri.27036.

- [9] Dubey S, Agarwal A, Nguyen S, Adebo D. Persistence of Late Gadolinium Enhancement on Follow-Up CMR Imaging in Children with Acute Myocarditis. Pediatric Cardiology 2020;41:1777–82. https://doi.org/10.1007/s00246-020-02445-5.
- [10] Chen Y, Sun Z, Xu L, Liu J, Li Y, Zhang N, et al. Diagnostic and Prognostic Value of Cardiac Magnetic Resonance Strain in Suspected Myocarditis With Preserved LV-EF: A Comparison Between Patients With Negative and Positive Late Gadolinium Enhancement Findings. Journal of Magnetic Resonance Imaging 2021. https://doi.org/10.1002/jmri.27873.
- [11] Moulia D. Myocarditis and COVID-19 vaccine intervals: international data and policies. n.d.
- [12] Cerqueira MD, Weissman NJ, Dilsizian V, Jacobs AK, Kaul S, Laskey WK, et al. Standardized Myocardial Segmentation and Nomenclature for Tomographic Imaging of the Heart. Circulation 2002;105:539–42. https://doi.org/10.1161/hc0402.102975.

Figure 1. Distribution of Late Gadolinium Enhancement (LGE) in American Heart Association Myocardial Segments[12]. Figure shows segment with number of patients and percent of cohort.

Figure 2. CMR images from 3 days after admission of a 16-year-old male who presented to emergency room with chest pain and elevated troponin 3 days after receiving Pfizer COVID-19 mRNA vaccine. Initial CMR. 1a and 1b. subepicardial to midmyocardial LGE in inferior and inferolateral LV wall from base to apex (arrows). 1c shows T2 hyper-intensity in similar segments, consistent with edema. 1d, 1e and 1f. Follow up CMR 4.4 months later. LGE still persistent but decreased from 26% to 19.84% (arrows), LVEF remained stable at 58%. There is improved T2 hyper-intensity.

Jonuly

	Initial (Mean±SD)	Follow up (Mean±SD)	P value
Echocardiographic LVEF %	59.4±6.0	62.6±2.8	<0.05
Electrocardiogram			
Abnormal	10 (62.5%)		
Normal	6 (37.5%)		
Peak Serum Troponin (ng/mL)	9.0± 5.2		
CMR LVEF %	54.5 ± 5.5	57.7 ±2.7	<0.05
CMR LGE % (n=15*)	13.5±8.3	7.7 ± 5.7	<0.001
CMR global longitudinal strain % (n=15*)	-16.0 ± 1.7	-16.4 ± 2.1	0.5

Table 1. Covid Vaccine-Associated Myopericarditis Findings in 16 patients

*Initial source images were not available for reanalysis for one patient.

LVEF% = LV ejection fraction

LGE %= percentage of late gadolinium enhancement

CMR = Cardiac MRI



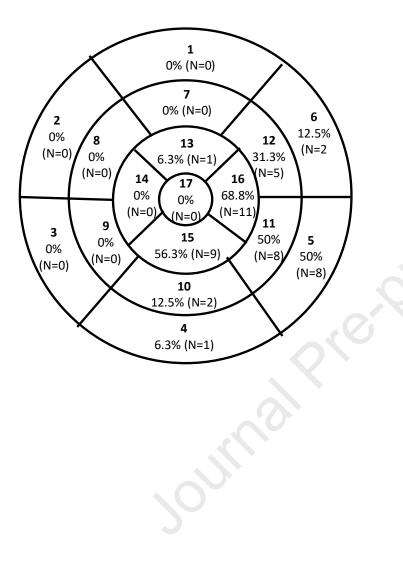

	• •	
AHA	Segment	
Segment	Location	
Number		
1	Basal anterior	
2	Basal anteroseptal	
3	Basal inferoseptal	
4	Basal inferior	
5	Basal inferolateral	
6	Basal anterolateral	
7	Mid anterior	
8	Mid anteroseptal	
9	Mid inferoseptal	
10	Mid inferior	
11	Mid inferolateral	
12	Mid anterolateral	
13	Apical anterior	
14	Apical septal	
15	Apical inferior	
16	Apical lateral	
17	Арех	
-		



